

Bilateral Pulmonary Thromboembolism in a Post-COVID Patient

Claribel Plain Pazos ^{1*}, Anel Pérez de Alejo Alemán ², Carmen Rosa Carmona Pentón ¹, Nubia Blanco Balbeito ³, Anisbel Pérez de Alejo Plain ⁴, Geidy Barreras Elias ⁵, Daysi Treto Bravo ⁶

¹ Specialist of I and II Degree in Comprehensive General Medicine, Assistant Professor, Faculty of Medical Sciences of Sagua la Grande, Cuba.

² I Degree Specialist in Internal Medicine. Assistant Professor, Provincial General University Hospital "Mártires del 9 de Abril", Sagua la Grande, Villa Clara, Cuba.

³ Doctor of Pedagogical Sciences, Full Professor, Faculty of Medical Sciences of Sagua la Grande, Villa Clara, Cuba.

⁴ 4th Year Student of Medicine, Faculty of Medical Sciences of Sagua la Grande. Villa Clara, Cuba.

⁵ I Degree Specialist in Radiology, Pediatric Hospital "Eduardo Agramonte Piña", Camagüey, Cuba.

⁶ I Degree Specialist in Obstetrics and Gynecology, Assistant Professor, "Idalberto Revuelta" Polyclinic, Sagua la Grande, Villa Clara, Cuba.

***Corresponding Author:** Claribel Plain Pazos, Specialist of I and II Degree in Comprehensive General Medicine, Assistant Professor, Faculty of Medical Sciences of Sagua la Grande, Cuba.

Received date: September 11, 2022; Accepted date: September 28, 2022; Published date: October 10, 2022

Citation: Claribel Plain Pazos, Anel Pérez de Alejo Alemán, Carmen Rosa Carmona Pentón, Nubia Blanco Balbeito, Anisbel Pérez de Alejo Plain et al (2022). Bilateral Pulmonary Thromboembolism in a Post-COVID Patient. *Archives of Clinical Investigation*, 1(1) DOI:10.31579/2834-8087/002

Copyright: © 2022 Claribel Plain Pazos, This is an open access article distributed under the Creative Commons Attribution License, which permits unrestricted use, distribution, and reproduction in any medium, provided the original work is properly cited.

Abstract

Pulmonary thromboembolism (PTE) is a disease that is difficult to diagnose, and is a problem in the global health system. It is one of the complications described in COVID-19. We present a case of a 49-year-old man, with a history of being a smoker who, ten days after having suffered from COVID 19, begins with right hemithorax pain, cough with yellowish expectoration, slight shortness of breath and tiredness on exertion. Interpreted as post-COVID pneumonia and antibiotic treatment is indicated. He does not improve and an EKG is performed which shows rapid response atrial fibrillation. An AndioCT is performed with which he is diagnosed with bilateral pulmonary thromboembolism. It evolves towards healing with treatment with Fraxiheparin. Pulmonary thromboembolism is a feared complication of COVID-19, which requires rapid diagnosis to ensure adequate treatment to achieve patient recovery and prevent death.

Keywords: Covid-19; pulmonary thromboembolism; right bundle branch block

Introduction

Pulmonary thromboembolism (PTE) is a disease that is difficult to diagnose, and is a problem in the global health system. It is the third leading cause of cardiovascular death, after coronary heart disease and stroke. It is not a disease that can be reliably excluded without the aid of expensive imaging studies and some laboratory tests.[1,2] In epidemiological studies, annual incidence rates of PE are 39-115 per year. 100,000 inhabitants.[3]

After December 2019, with the arrival of the coronavirus and COVID-19, an increase in the disease has been seen. One of the complications described in COVID-19 is pulmonary thromboembolism (PTE). The coronavirus increases the risk of suffering from this disease. The annual reported incidence of venous ET is between 23 and 69 per 10,000 population, with approximately one third of patients with pulmonary thromboembolism and two thirds with deep vein thrombosis (DVT).[4] In a study by García Lledo et al. to the. In Madrid Spain in 2020, an increase in the incidence of PTE was determined during the first months

of the COVID-19 pandemic, with a risk up to 4.5 times higher than that of the same period of the previous year. [5]

Occasionally, PE is observed in patients whose respiratory symptoms rapidly worsen and fall into acute respiratory syndrome, increasing the risk of death. On the other hand, it is suggested that there is a direct relationship between the risk of PTE and D-dimer values. [4] 15% of sudden unexplained death is caused by pulmonary thromboembolism, the mortality rate from undiagnosed PE can be as high as 30%. [2]

There is no isolated test to help us confirm or rule out PE; that is why its diagnosis is based on several pillars: clinical suspicion, analytical data and imaging test. [1]

The treatment of choice is anticoagulation. [2] All patients with a diagnosis of acute PE, unless there is a contraindication, should be appropriately and promptly anticoagulated with unfractionated heparin or low molecular weight heparin. [1]

Presentation of the case

Male patient, white race, 49 years old with a history of being a smoker who began with a fever of 38.5°C, dry cough, weakness, general malaise, PCR is performed, which is positive for coronavirus, he is diagnosed with Covid-19 carrying symptomatic treatment, improving symptoms. Ten days later he began with pain in the right hemithorax, cough with yellowish expectoration, discreet shortness of breath and tiredness on exertion.

Physical examination found nothing relevant. FR 20´

Complementary Exams:

WBC: 14.9×10^9 neutrophils 74,6 %.

D-dimer 80

Electrocardiogram: Normal. sinus rhythm

Chest radiography: Image of inflammatory condensation at the level of the right ilium (Figure 1).

It is interpreted as post-covid pneumonia and antibiotic treatment is indicated.

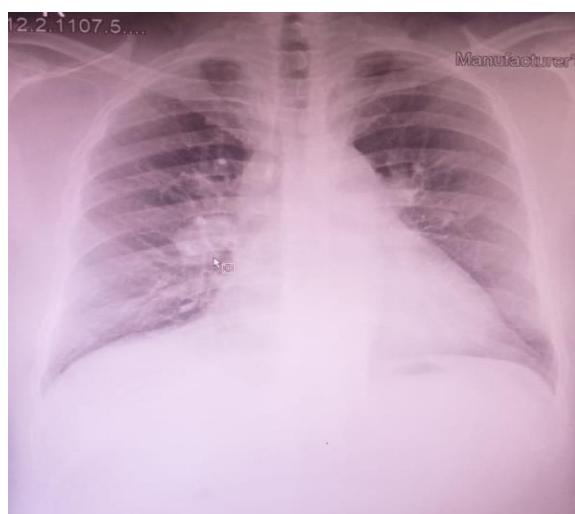

Figure 1: Chest X Ray: Image of inflammatory condensation at the level of the right ilium

After starting treatment, the cough and expectoration decreased, although it did not completely disappear, he continued with pain in the right hemithorax and in the interscapular region, in addition to dyspnea and tiredness on exertion.

After six days of antibiotic treatment, as symptoms persisted, an electrocardiogram was performed, diagnosing atrial fibrillation with rapid

response. FC 150 X´. Echocardiogram with normal systolic function and slight pulmonary hypertension.

AngioCT was decided to perform due to suspicion of PE given the patient's history and the results of the EKG and Echocardiogram, finding partial condensation of the lower segment of the left lower lobe (Figure 2 A) and posterior and lateral of the right lower lobe (Figure 2 B) corresponding to bilateral PET.

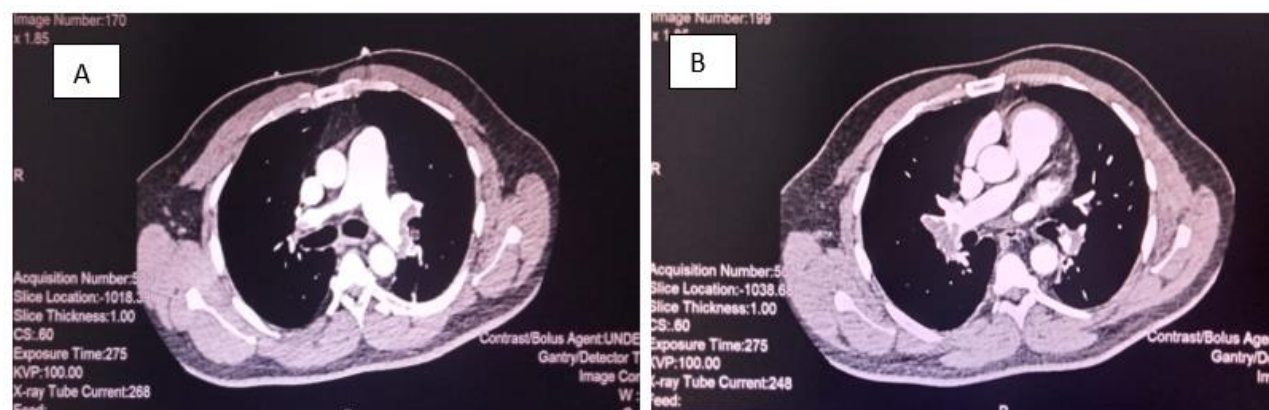

Figure 2: A left PET. B right PET

Anticoagulant treatment with low molecular weight heparin (Fraxiheparin 1mg/kg SC), Digoxin 0.25mg IV daily, Amiodarone 200mg Oral daily was indicated. At 48 hours, the rhythm becomes sinus and the symptoms improve.

The patient presents a satisfactory evolution, completing the scheme with therapeutic anticoagulation with low molecular weight heparin, without dyspnea or chest pain. Medical discharge with outpatient management with oral anticoagulants Oral Warfarin 7 mg daily is considered. The patient is currently being followed up for a symptom-free consultation.

Discussion

COVID-19 increases the risk of PTE production, which can appear during the course of the disease or after it,[4] as occurred in the present case.

The most frequent symptom is dyspnea, it manifests when the clot obstructs proximal portions of the pulmonary vasculature, it can manifest pleural irritation and pleuritic-type pain in up to 50% of patients, sometimes accompanied by cough and hemoptysis. [1] The patient studied presented dyspnea, pain and cough, but since these symptoms are common for pneumonia and it is a post-COVID patient, who had a chest X-ray suggestive of pneumonia and a negative D-Dimer, it is suspected initially from Post-COVID Pneumonia.

Several bibliographies indicate PE as one of the complications described in COVID-19. The coronavirus increases the risk of suffering from this disease. [4] The non-improvement of the patient's clinical picture despite antibiotic treatment and the appearance of Atrial Fibrillation with rapid response leads to suspicion of the presence of PE.

D-Dimer is the product of fibrin proteolysis in the thrombus. It has a high negative predictive value and as such is used to exclude thromboembolic disease.[6] In this case, initially at the onset of symptoms, the D-Dimer was negative, so this diagnosis was wrongly excluded.

The electrocardiogram in the context of a massive PTE shows a series of pathophysiologically interesting findings, although not very specific from the diagnostic point of view, such as the following in frequency of appearance: 1. Sinus tachycardia 2. T wave inversion 3. Block right bundle branch of His 4. S1Q3T3 pattern.[6] However, other authors report that a finding of unknown atrial fibrillation can lead to suspicion of PE,[1] coinciding with what was found in the current case.

Computed tomography angiography, or AngioCT allows the visualization of the thrombus in the pulmonary vasculature through the use of contrast medium, although the fact that the presence of the thrombus cannot be demonstrated does not exclude the disease.[4,6] AngioCT in this patient

showed a partial condensation of the lower segment of the left lower lobe and posterior and lateral of the right lower lobe, which allowed the diagnosis of bilateral PE.

The main management of this disease consists of anticoagulation, for which the use of low molecular weight heparins is preferred. [1,4,6] The patient studied was prescribed anticoagulant treatment with low molecular weight heparin (Fraxiheparin 1mg/kg SC), Digoxin 0.25mg IV daily, Amiodarone 200mg Oral daily, achieving recovery.

Conclusions

Pulmonary thromboembolism is a feared complication of COVID-19, which requires rapid diagnosis to ensure adequate treatment to achieve patient recovery and prevent death.

References:

1. Piñar Sancho G, Abarca Zúñiga V, Moya Corea S. (2021). Diagnóstico y manejo actualizado del tromboembolismo pulmonar agudo. *Revista Médica Sinergia* 6 (1): e633.
2. Pérez Domínguez Julio Alberto, Ortega Varón Yalili Ramona, Leblanch Pérez Lisett, Medel AvílesOdalis, Rodríguez Peña Marian Maité. Factores influyentes en la muerte por tromboembolismo pulmonar. *Multimed [Internet]*. 2021 Jun [citado 2022 Ene 19] ; 25(3): e1974. Disponible en:
3. Konstantinides SV, Meyer G, Becattini C, Bueno H, Geersing GJ, Harjola VP, et al. (2020). 2019 ESC Guidelines for the diagnosis and management of acute pulmonary embolism developed in collaboration with the European Respiratory Society (ERS). *European Heart Journal* (2020) 41(4): 543-603.
4. Sosa-Frias A. Tromboembolismo pulmonar en paciente con escasa sintomatología por COVID-19, atendido en el hospital cubano en Catar. *Revista Electrónica Dr. Zoilo E. Marinello Vidaurreta [Internet]*. 2020 [citado 19 Ene 2022]; 45 (6) Disponible en:
5. García-Lledó, M. del Palacio-Salgado, C. Álvarez-Sanz, M.M. Pérez-Gil, Á. Cruz-Díaz, (2021). Tromboembolismo pulmonar durante la pandemia por SARS-CoV-2: características clínicas y radiológicas, *Revista Clínica Española*.
6. Pulmonar: abordaje diagnóstico y manejo. *Revista Ciencia Y Salud Integrando Conocimientos*, 5(5), Pág. 7–18.

Ready to submit your research? Choose ClinicSearch and benefit from:

- fast, convenient online submission
- rigorous peer review by experienced research in your field
- rapid publication on acceptance
- authors retain copyrights
- unique DOI for all articles
- immediate, unrestricted online access

At ClinicSearch, research is always in progress.

Learn more <https://clinicsearchonline.org/journals/clinical-investigation>

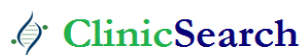

© The Author(s) 2022. **Open Access** This article is licensed under a Creative Commons Attribution 4.0 International License, which permits use, sharing, adaptation, distribution and reproduction in any medium or format, as long as you give appropriate credit to the original author(s) and the source, provide a link to the Creative Commons licence, and indicate if changes were made. The images or other third party material in this article are included in the article's Creative Commons licence, unless indicated otherwise in a credit line to the material. If material is not included in the article's Creative Commons licence and your intended use is not permitted by statutory regulation or exceeds the permitted use, you will need to obtain permission directly from the copyright holder. To view a copy of this licence, visit <http://creativecommons.org/licenses/by/4.0/>. The Creative Commons Public Domain Dedication waiver (<http://creativecommons.org/publicdomain/zero/1.0/>) applies to the data made available in this article, unless otherwise stated in a credit line to the data.